Imagerie TEP des Pheochromocytomes et Paragangliomes en 2017

David Taïeb

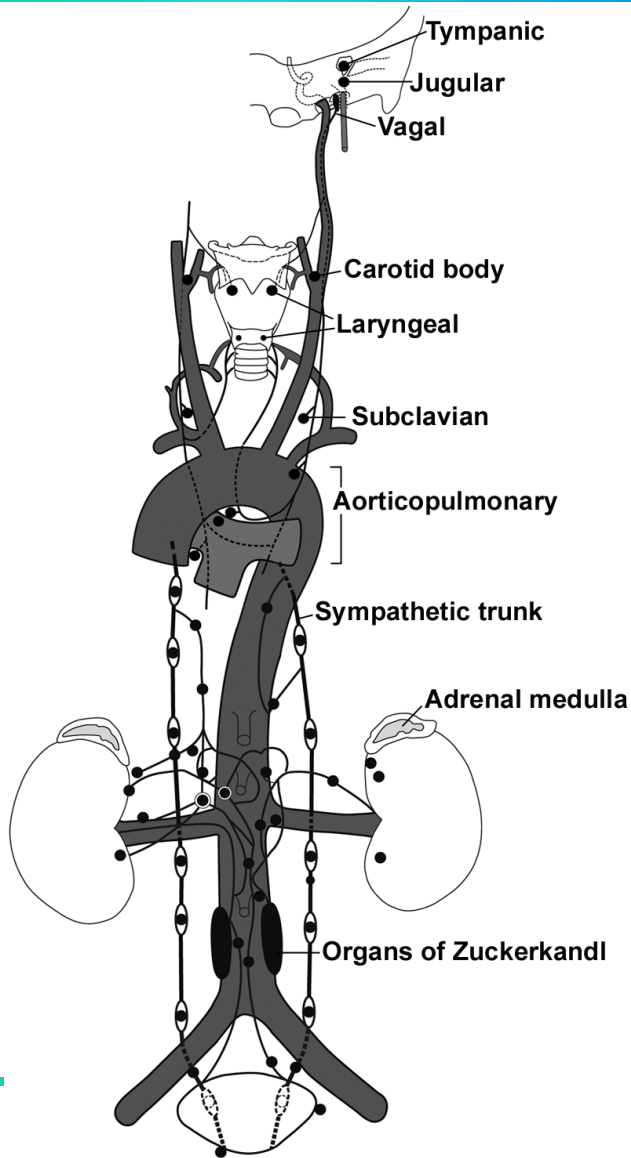

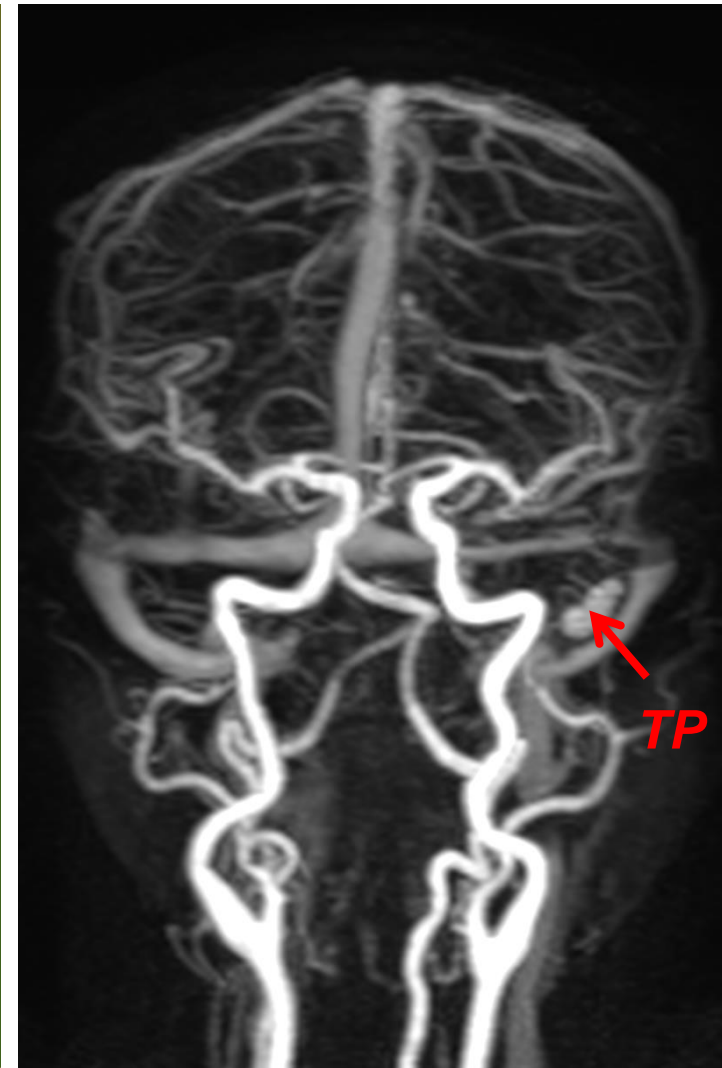

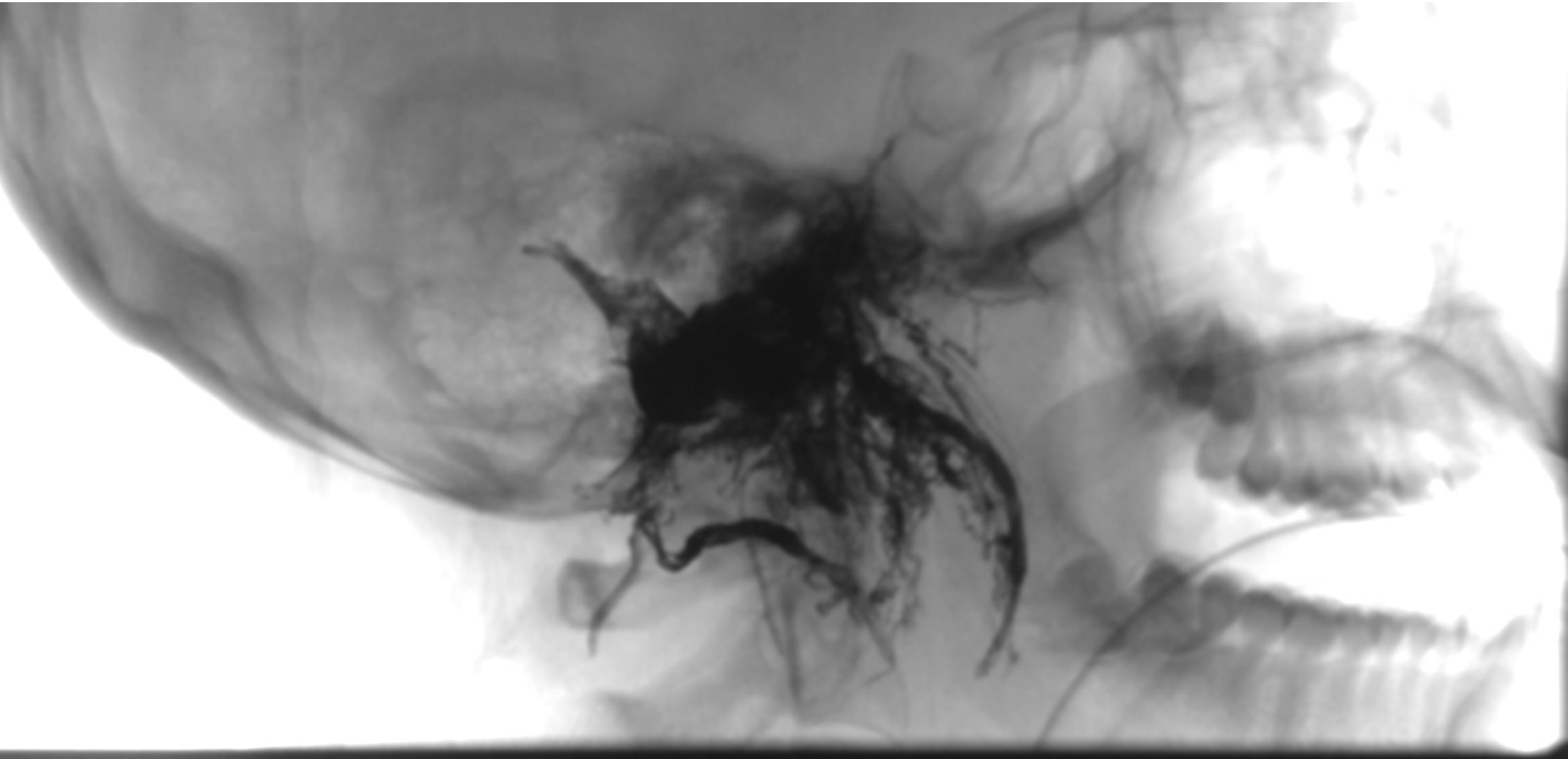

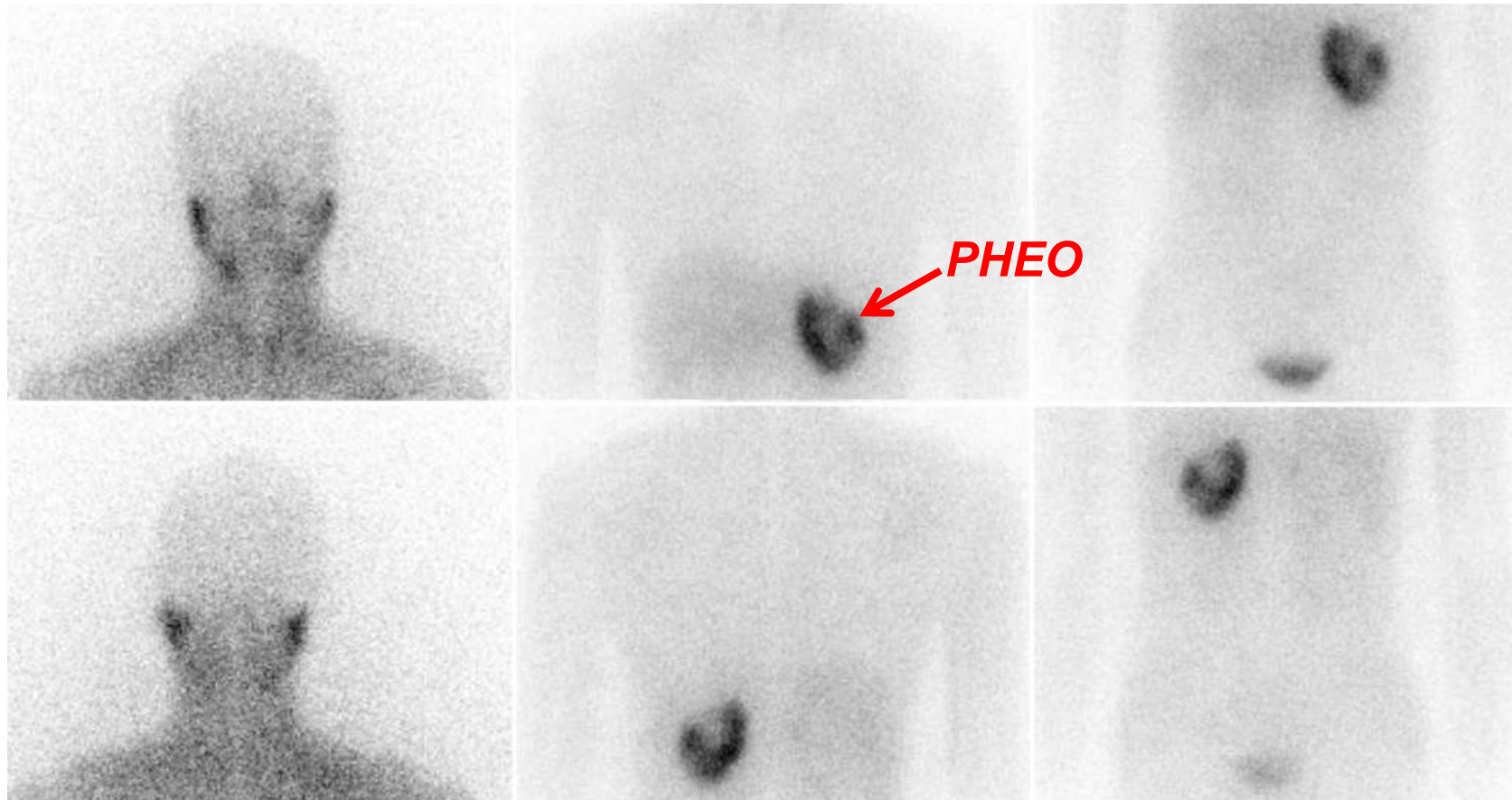

PHEOs: Se: 83-100% (52-75% in hereditary), Sp>95%

PGLs: 18-50% (Se-HNPGLs: <20%)

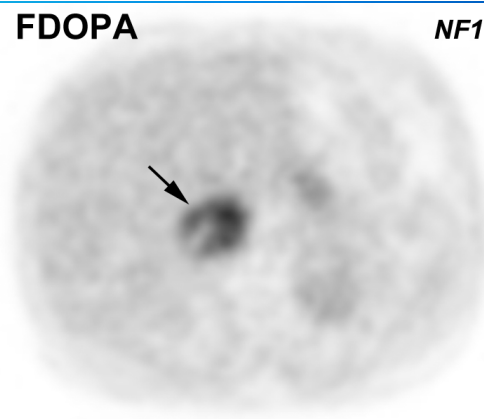

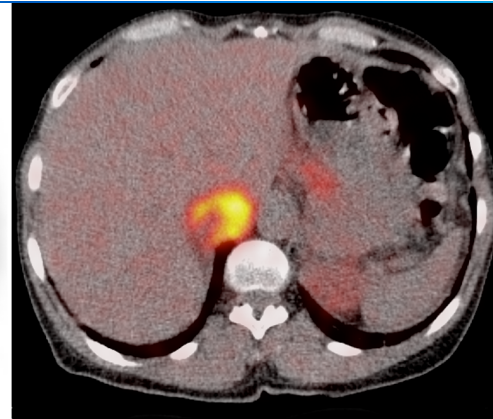

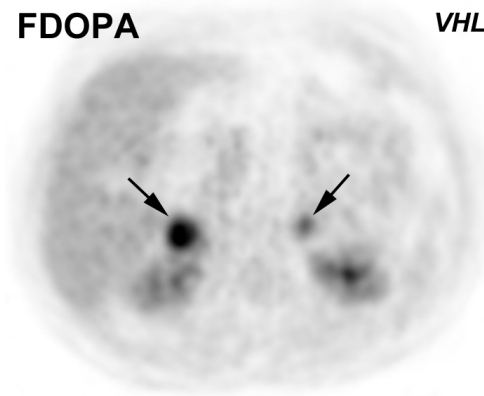

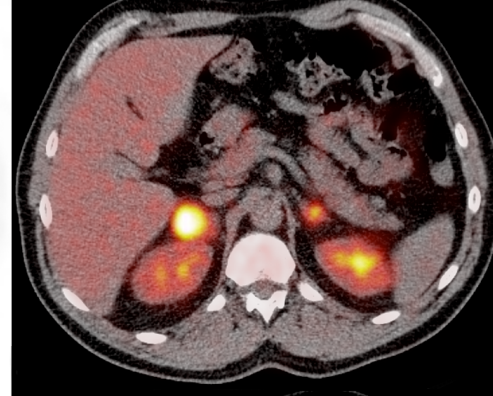

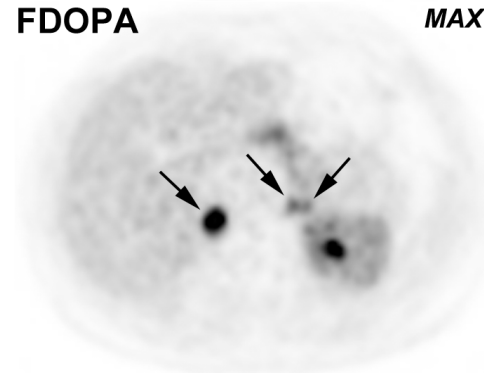

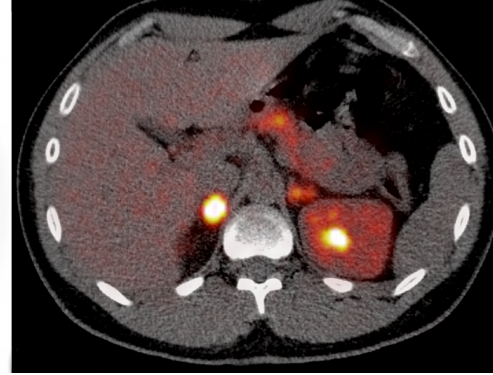

Se>90%, Sp> 90%

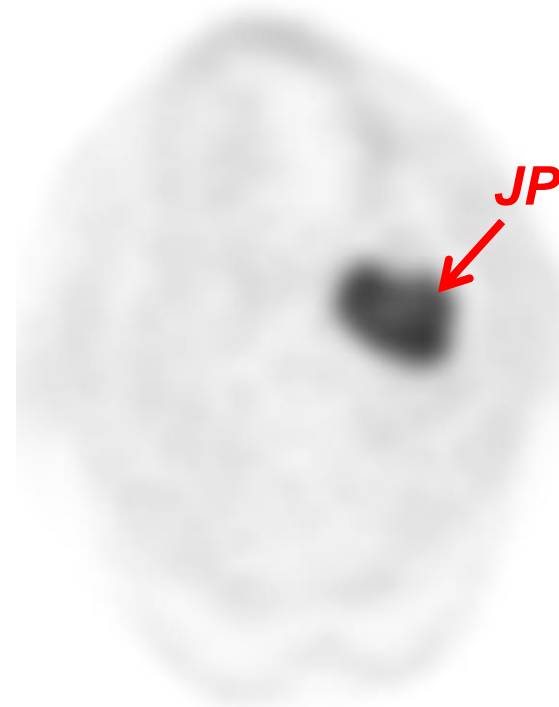

JP: Jugular PGL



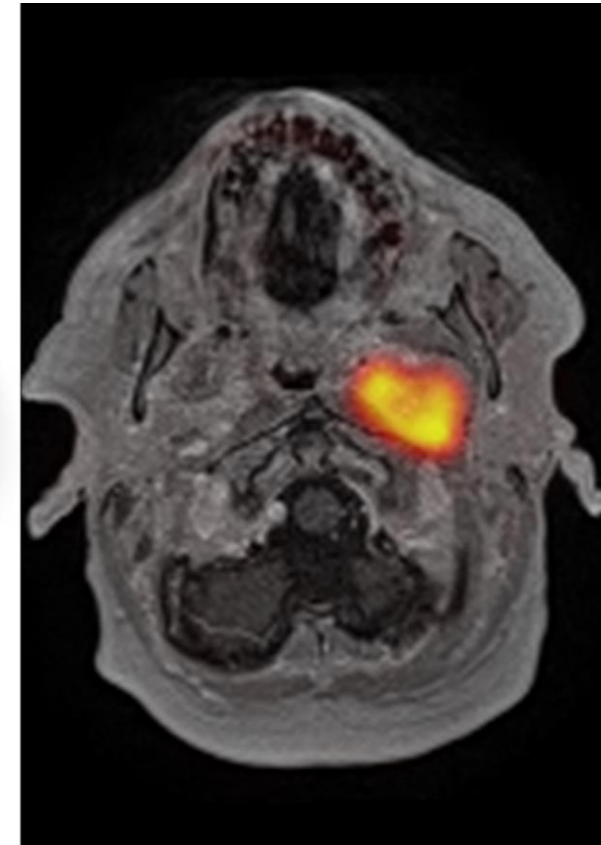

Fusion DOPA/MR

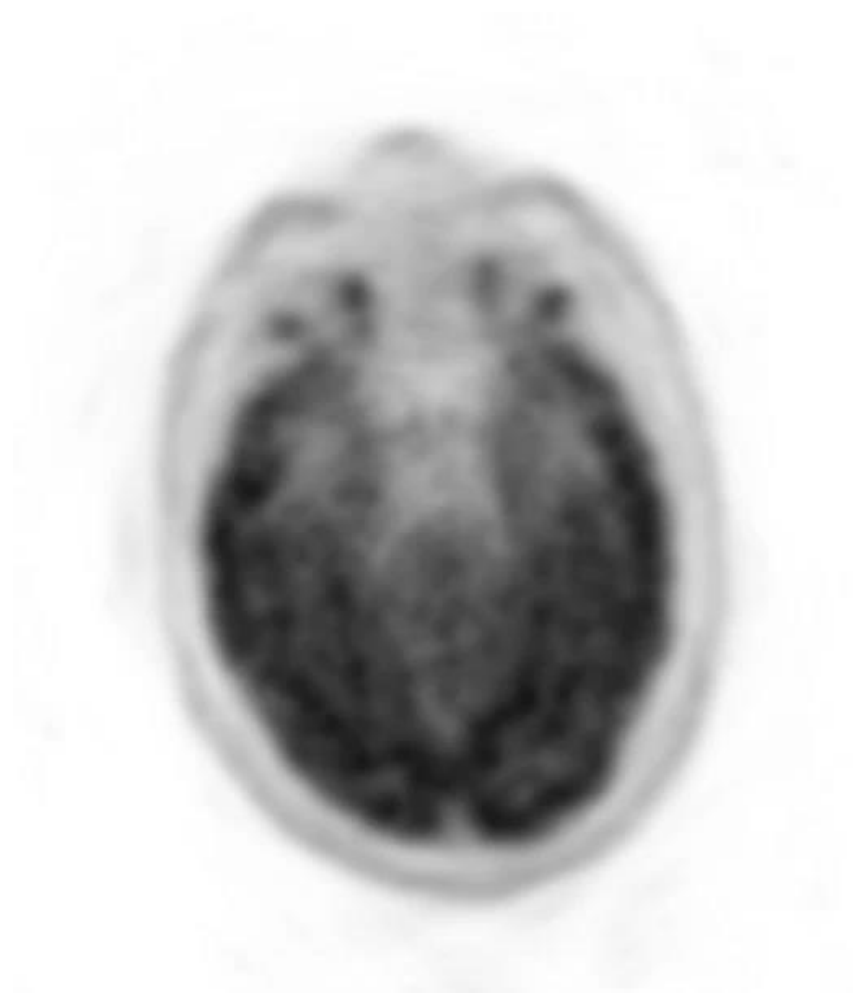

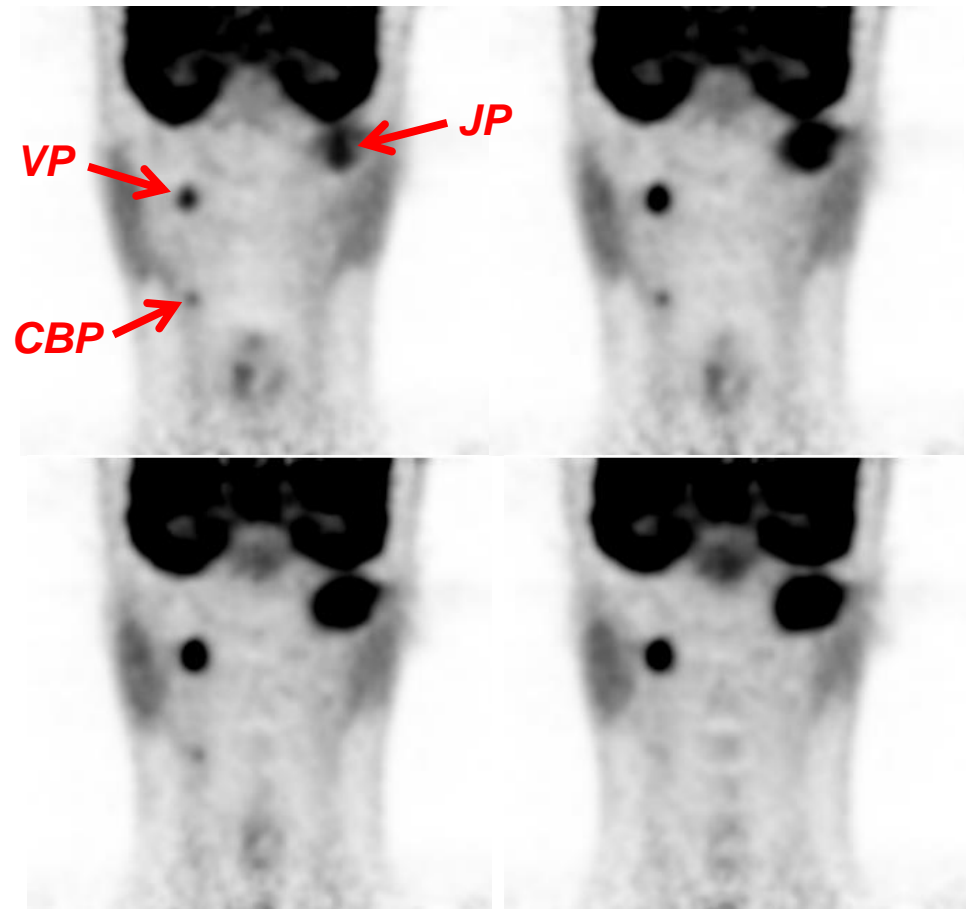

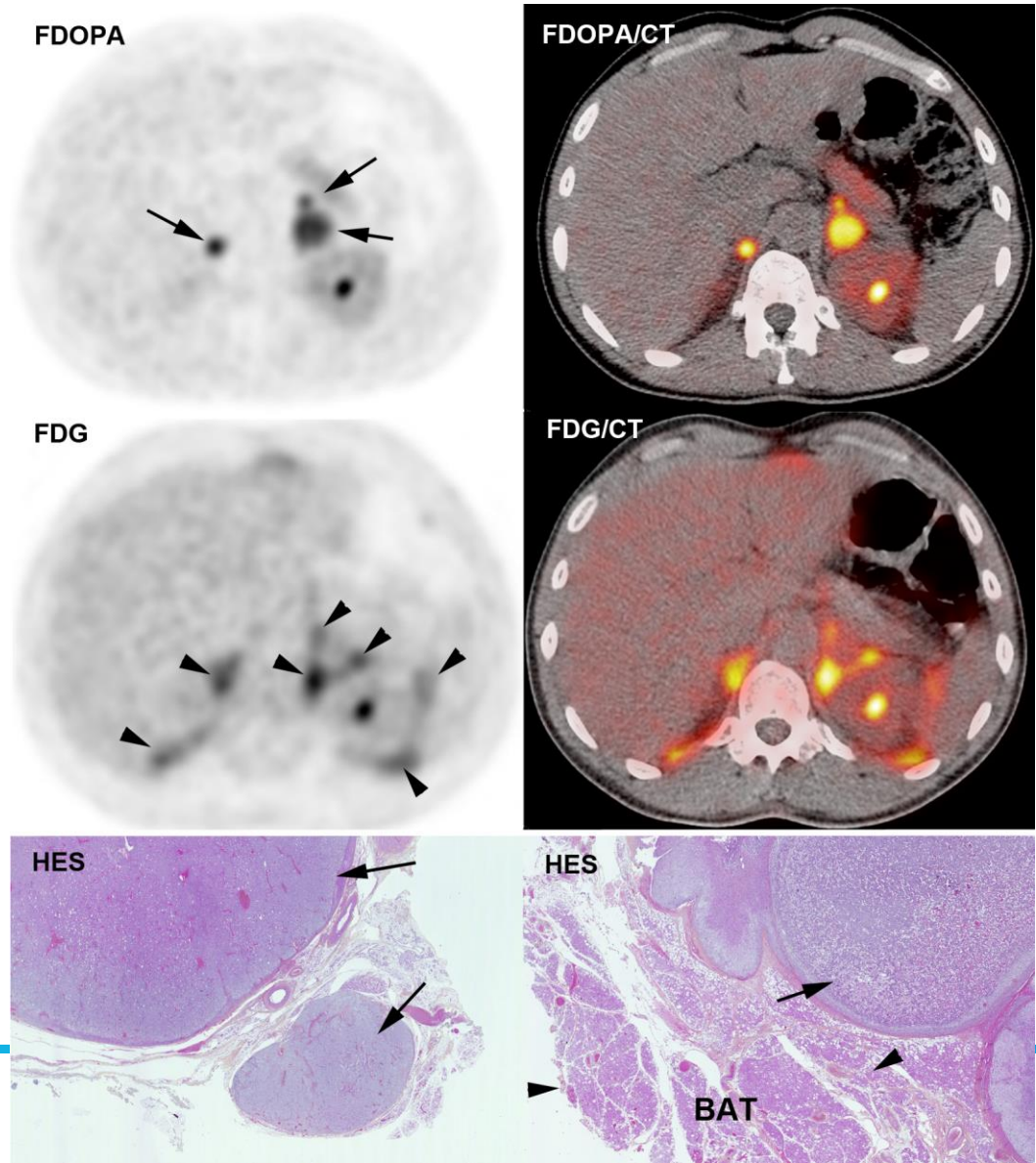

DOTATATE



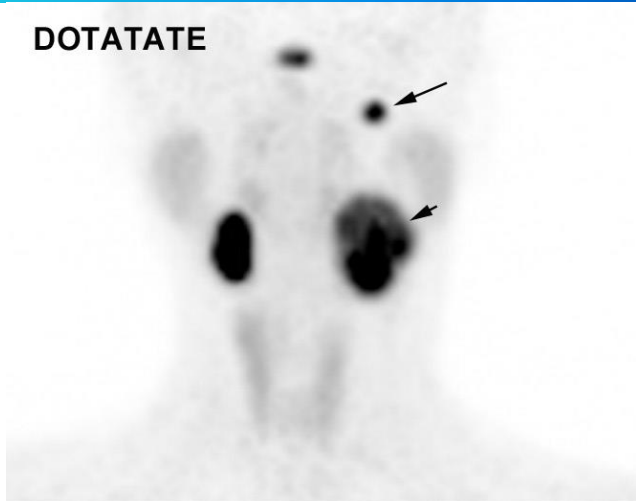

FDOPA







	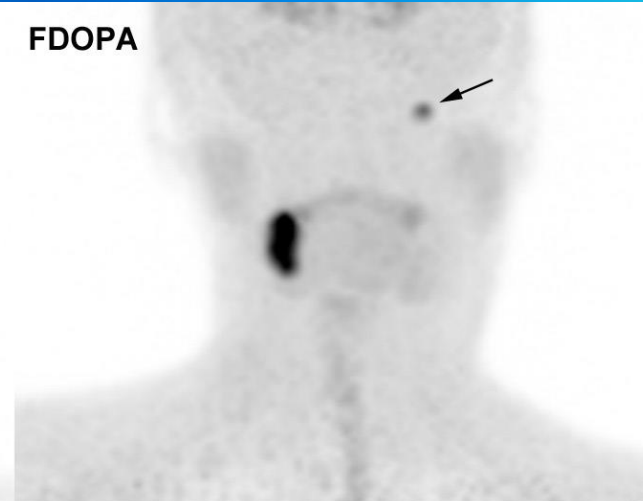 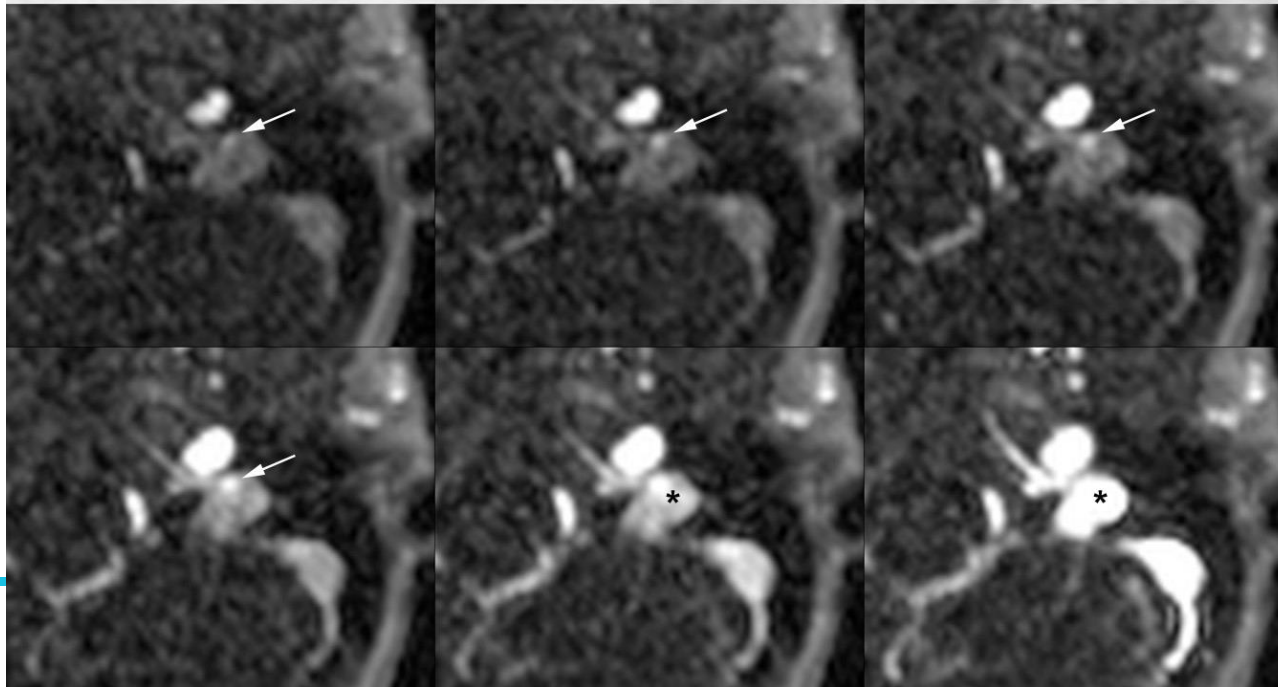 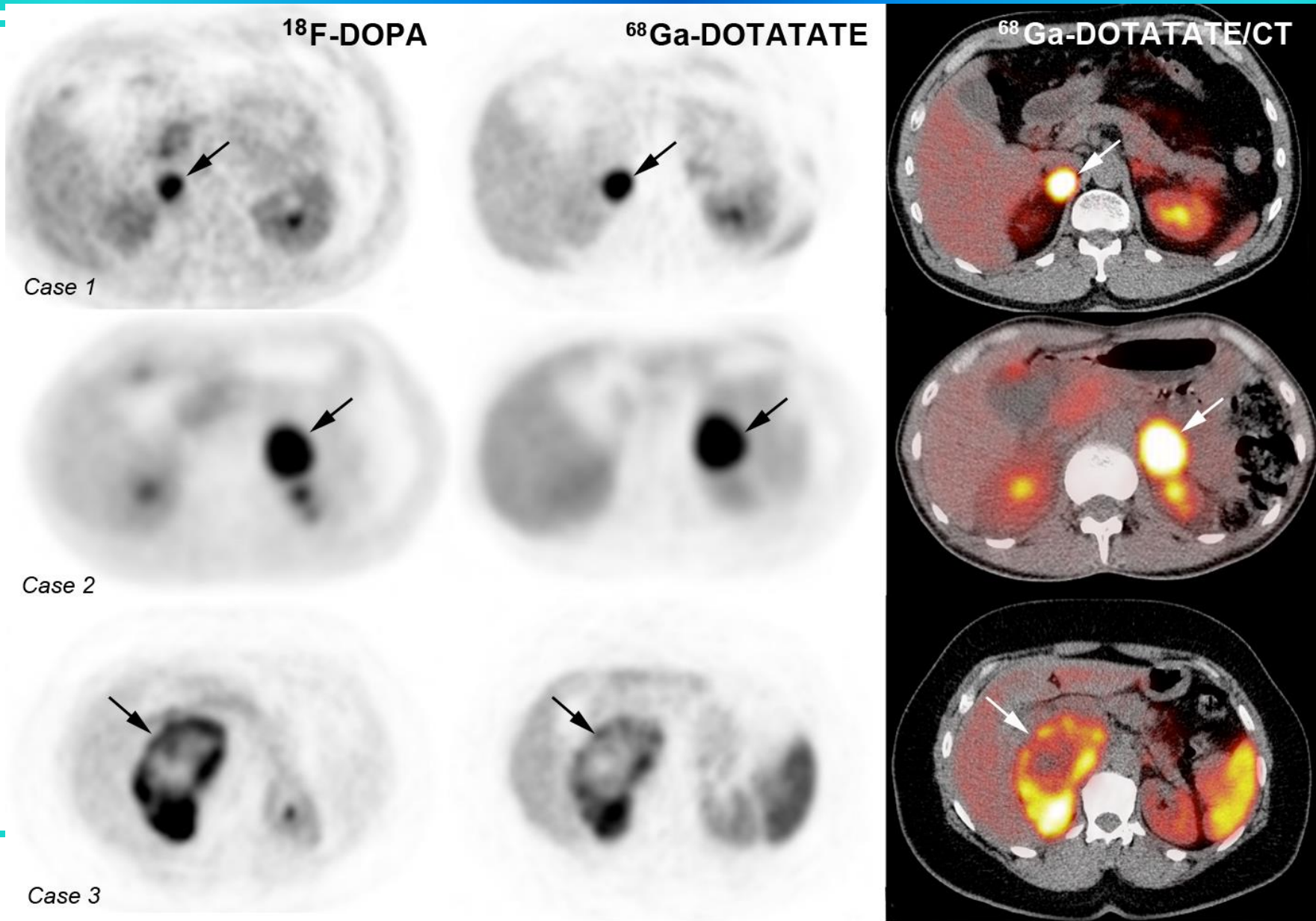  1ère intention	2ème intention
PHEO sporadique/NEM2/NF1	DOPA	MIBG ou SSA
PGL craniocervical sporadique	SSA	DOPA
PGL abdominal/thoracique et/ou multiple et/ou mutation SDH	SSA	FDG+DOPA